GOLI PADMAJA 02/06/2022 10:37:14

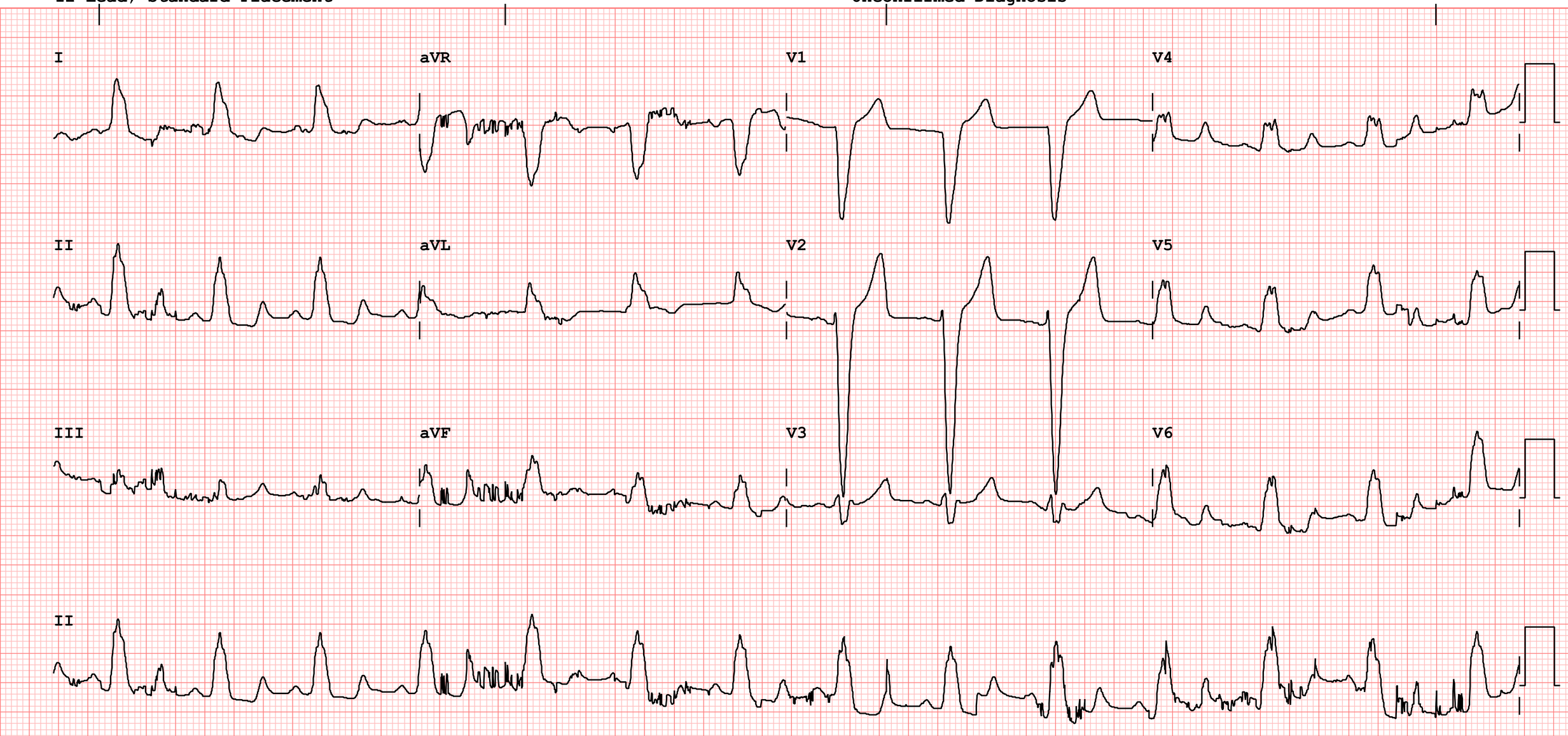
52 Years Female SRINIVASA HEART CENTRE,HNK,WGL.

Rate	84	. SINUS TACHYCARDIA	rate> 99
RR	714	. MULTIFORM VENTRICULAR PREMATURE COMPLEXES	short R-R, variable morphology
PR	144	. CONSIDER LEFT ATRIAL ENLARGEMENT	wide or notched P waves
QRSD	163	. LEFT BUNDLE BRANCH BLOCK	QRSd>120, broad/notched R
QT	442	. BASELINE WANDER IN LEAD(S) V1,V2	
QTcB	523		
QTcF	495		
--AXIS--			
P	64		
QRS	41		
T	108		

- ABNORMAL ECG -

12 Lead; Standard Placement

Unconfirmed Diagnosis



Device: Speed: 25 mm/sec Limb: 10 mm/mV Chest: 10.0 mm/mV F 60~ 0.15-150 Hz 100B CL P?